



PATIENT

Nova Pulino

SPECIES

Canine

BREED

French Bulldog

SEX

F

AGE

4

WEIGHT

24.6

PRESENTING CLINICAL SIGNS

bred 5 weeks ago

Abnormal PE/Chem/CBC/UA Results: Distended abdomen

PREGNANCY CHECK

Multiple viable fetuses present with color Doppler positive assessment of fetal blood flow. An example of fetal body diameter measured 1.88 cm. Evidence of early skeletal mineralization was present.

ULTRASONOGRAPHIC FINDINGS

Primary

- Confirmed pregnancy - multiple viable fetuses present

INTERPRETATION OF THE FINDINGS & FURTHER RECOMMENDATIONS

An accurate count of current viable fetuses was not possible. Estimated gestational age based on body diameter and evidence of early skeletal mineralization is ~ 42 to 46 days. Correlation with breeding date recommended.

Abdominal radiographs when appropriate recommended for accurate fetal count. Estimated gestational age is an approximate number.

INTERPRETED BY

R. McKenzie Daniel,
DVM, DABVP
(Canine and Feline)

IMAGING PERFORMED BY

Dr Sharkawy

HOSPITAL NAME

Kew Gardens Animal
Hospital

REFERRING VET

Dr Nader

INVOICE

23108

DATE

12/03/2025

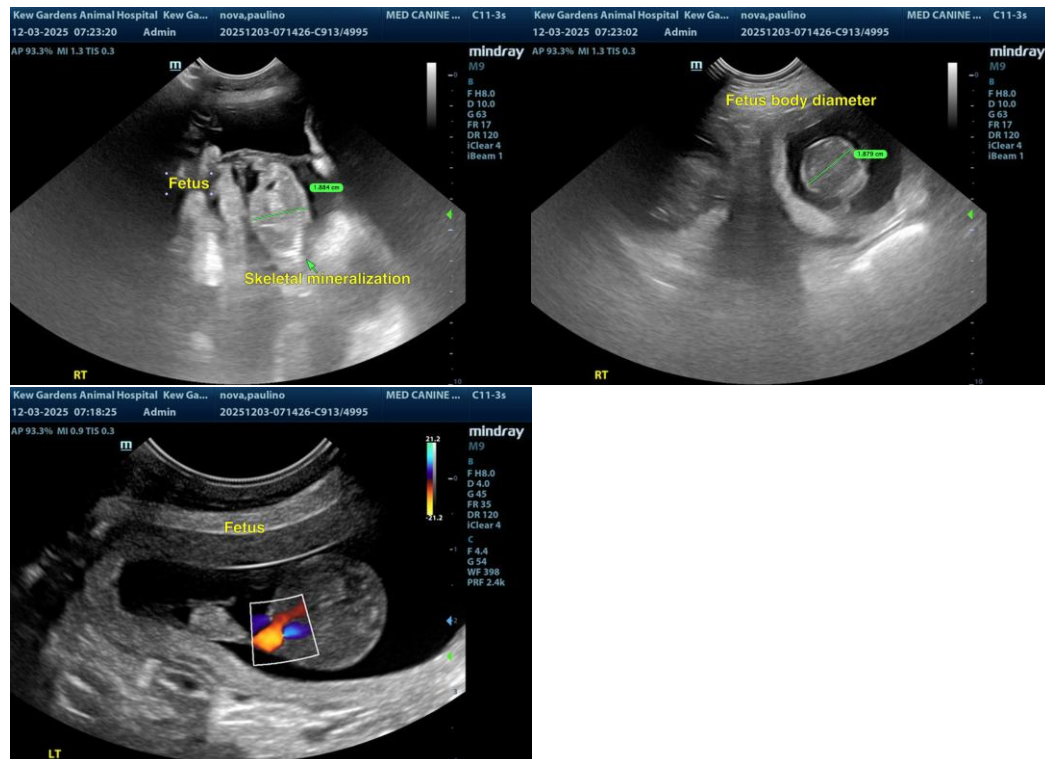



PATIENT

Nova Pulino

The information and recommendations provided are based on the images presented by the referring veterinarian/sonographer. No evaluation can be communicated regarding pathology that was not visible in the image/video clips provided.

SPECIES

Canine

Thank you for this referral. If the clinical or image interpretation does not parallel your findings or if I can be of any further assistance, please contact me.

BREED

French Bulldog

R. McKenzie Daniel, DVM, DABVP (Canine/Feline Practice)
info@sonopath.com

SEX

F

AGE

4

WEIGHT

24.6

INTERPRETED BY

R. McKenzie Daniel,
DVM, DABVP
(Canine and Feline)

IMAGING PERFORMED BY

Dr Sharkawy

HOSPITAL NAME

Kew Gardens Animal
Hospital

REFERRING VET

Dr Nader

INVOICE 23108

DATE
12/03/2025